Lower Spine - Anterior View

Sacr



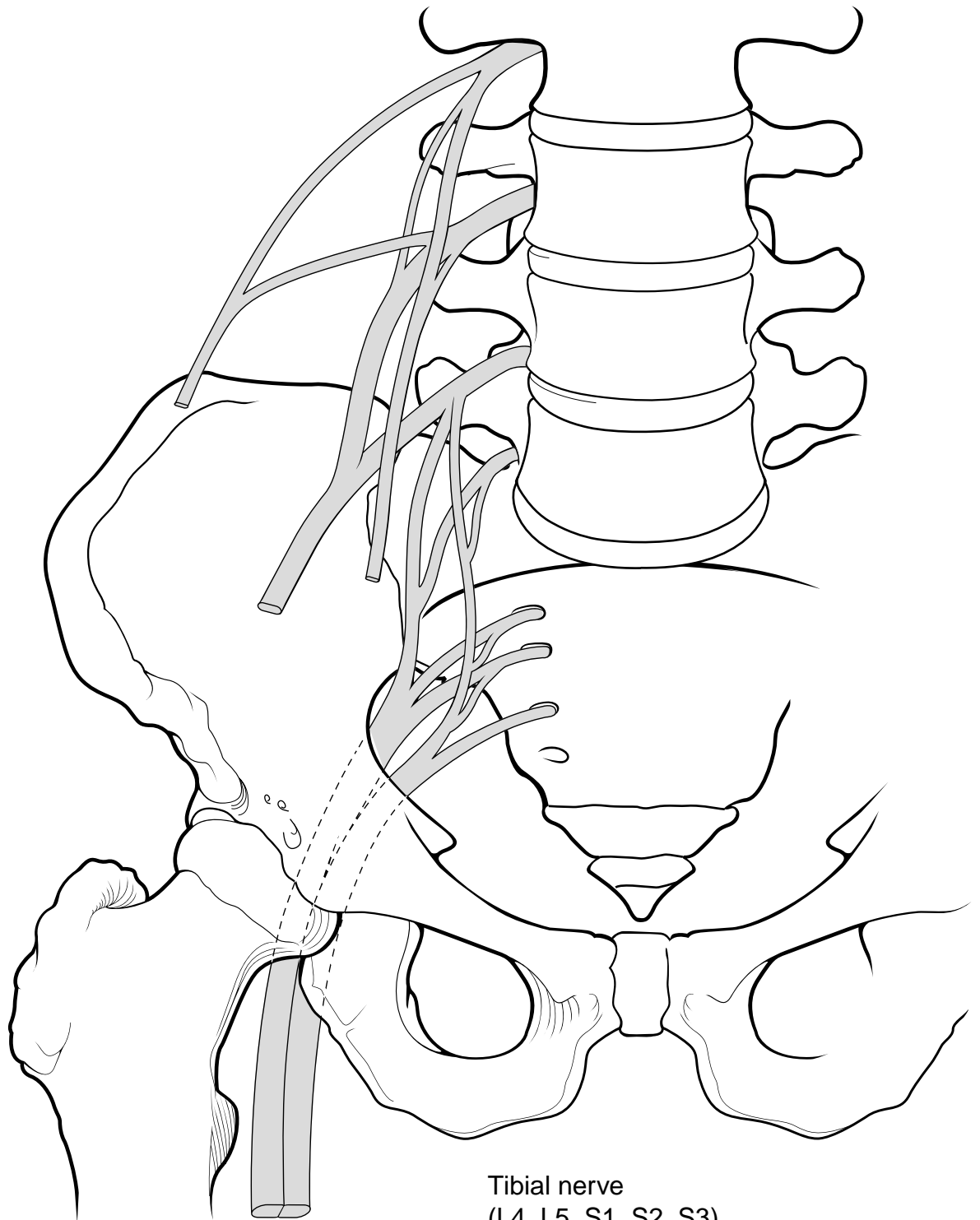

Tibial nerve  
(L4, L5, S1, S2, S3)

Common peroneal  
nerve (L4, L5, S1, S2)

Sciatic  
nerve